

Anesthesia Management of Head and Neck Surgery in the Adult

Caleb A. Rogovin, CRNA, MS, CCRN, CEN

University of Maryland School of Nursing

Nurse Anesthesia Program



UNIVERSITY OF MARYLAND

SCHOOL OF NURSING

PANA 2005 Fall Symposium

Global Objectives

- Discuss “Airway is not the most important thing, it is the only thing”
- Discuss current trends in anesthesia management of head and neck surgery in the adult patient
- Identify ways to make fun of Otorhinolaryngologists

Airway Anatomy

- An understanding of the anatomical structures of the airway are important to allow for establishing, maintaining and reestablishing the airway

Anatomy of the Airway

- Nose
 - Nasal Cavity
 - Lateral Walls
 - Posterior Nares (Choana)
- FUNCTION
 - Conduit to the lower respiratory tract
 - Warming, humidification and cleansing of inspired air
 - Olfaction
 - Phonation (Additional resonating chamber for certain consonants)

Airway Anatomy CONTINUED

- Pharynx
 - Musculofascial tube that connects the nasal and oral cavities with the larynx and esophagus
- Three Sections
 - Nasopharynx
 - Oropharynx
 - Hypopharynx

Airway Anatomy CONTINUED

- Why I Hate the Pharynx
 - Delicate muscular framework makes it prone to lacerations, false passages, dissection

Airway Anatomy CONTINUED

- NASOPHARYNX
 - Situated behind the nasal cavity
 - Associated with 5 passages
 - 2 nasal choanae
 - 2 eustacian tubes
 - 1 inferior outlet of the oropharynx

Airway Anatomy CONTINUED

- OROPHARYNX
 - Lies directly posterior to the oral cavity from the soft palate to the tip of the epiglottis inferiorly

Airway Anatomy CONTINUED

- HYPOPHARYNX

- Extends inferiorly from the upper edge of the epiglottis to the inferior edge of the cricoid cartilage and communicates with the oropharynx and the esophagus

Airway Anatomy CONTINUED

- LARYNX

- Continuous with the trachea
- Constrictor mechanism results in rapid closure that prevents food, liquid, and other foreign material from entering the lower airway
- Vocal Cords have a vibratory effect on the expiratory air column that produce the sounds used in voice production

Airway Anatomy CONTINUED

- Laryngeal Skeleton
 - Thyroid cartilage, Cricoid cartilage, Hyoid bone
 - Thyroid cartilage is responsible for the visible bump...AKA Adam's Apple
 - Cricoid cartilage
 - Only complete ring in the larynx and supports the posterior laryngeal structures
- Isaacs, R., Sykes, J. Anatomy and Physiology of the upper airway. *Anesthesiology Clin N Am* 20 (2002) 733-745

Tracheostomy

- References to the procedure in a Hindu text in 2000 B.C.
- 15th Century Prasovala...first successful
- 1799 George Washington died of an upper airway obstruction
 - His physician knew of the procedure but was unwilling to perform his first one on the first president

Tracheostomy

- 1830-1930
 - Performed only in emergencies for children suffocating from diphtheria
- 1907 Chevalier Jackson wrote a textbook in which he standardized the technique
 - Some of the basic equipment and techniques are still utilized today

Tracheostomy INDICATIONS

- Airway obstruction above or at level of larynx
- Respiratory failure requiring prolonged mechanical ventilation



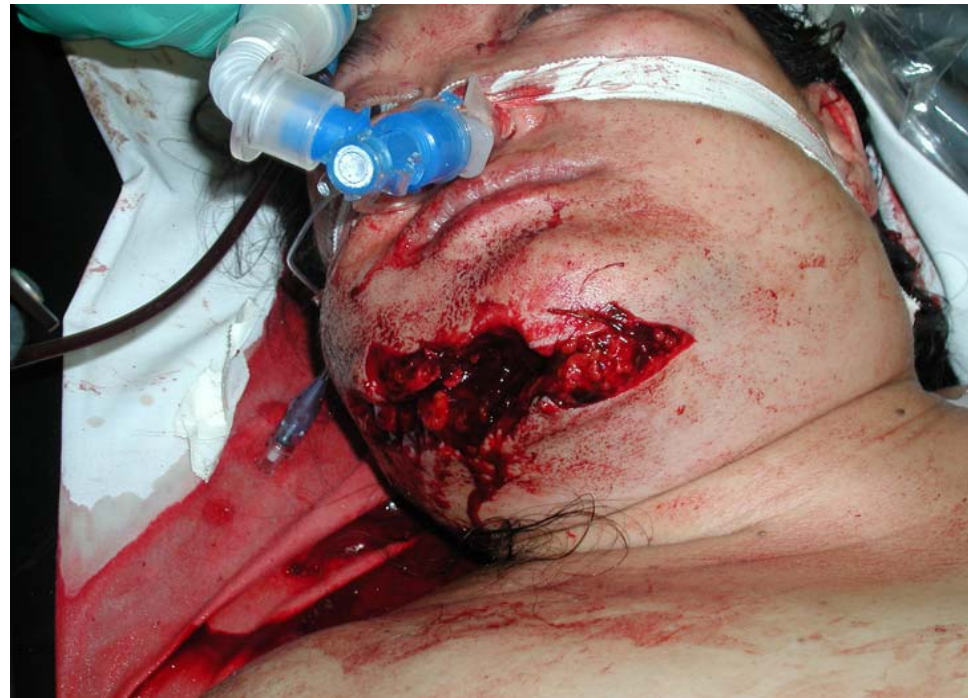

Tracheostomy Complications

- 1. Perioperative
- 2. Postoperative
- 3. Late/Postdecannulation

Anesthetic Implications Tracheostomy

- Evaluation
 - 1. Scheduled Procedure
 - 2. Emergent
- Type of procedure
 - 1. Open
 - 2. Percutaneous

Anesthetic Implications Tracheostomy

- Anesthesia Plan
 - Awake Trach
 - Endotracheal Tube Insitu
- “Bad breath is better than no breath at all”
 - Sometimes less is more
 - Any airway is better than no airway at all

SURGERY

